# Narrowed lumen of the right coronary artery in chronic chagasic patients is associated with ischemic lesions of segmental thinnings of ventricles.

Nadia Vieira Sambiase, Maria Lourdes Higuchi y Luiz Alberto Benvenuti.

Laboratory of Pathology of Heart Institute (InCor), University of Sao Paulo Medical School, Brazil.

Key words: Chagas' disease, ischemic lesions, steal phenomena, arrhythmia, fibrosis.

Abstract. Thinning of myocardial segments, mainly at the apex and basal posterior region of left ventricle, are frequent lesions in chronic chagasic cardiopathy (CCC), but still without a well determined etiology. Previously we found severe myocardial microvascular dilatation that could cause ischemia in watershed regions. In this study we analyzed whether narrowness in epicardial coronary arteries in CCC might explain these thinned ventricular lesions. Two groups of dilated hearts with similar weights were compared: eleven hearts from patients with CCC versus four hearts from patients with dilated cardiomyopathy (IDCM). As normal controls we studied three non dilated normal weight hearts. There were no atherosclerotic plaques in the main branches of epicardial coronary arteries and cross-sectional luminal areas of proximal and distal segments were histologically measured. It was found that CCC hearts presented a lower mean luminal area in the right coronary artery (RCA) branch than IDCM, in proximal  $(4.3 \pm 1.4 \text{ vs } 6.6 \pm 2.0 \text{ mm}^2; \text{ p}=0.02)$ and in distal (1.6  $\pm$  1.0 vs 3.4  $\pm$  0.9 mm<sup>2</sup>; p= 0.01) segments, with no statistical differences with normal hearts  $(2.7 \pm 1.3 \text{ and } 1.5 \pm 0.3 \text{ mm}^2)$  in proximal (p=0.2) and distal (p=0.11) sections. In conclusion thinning of ventricular wall in CCC patients seems to be ischemic lesions in the peripheral territory irrigated by the right coronary artery, possibly due to a steal phenomenon by the left coronary, induced by micro vessels dilatation.

Corresponding author: Nadia Vieira-Sambiase. Laboratory of Pathology, Heart Institute (InCor) of University of Sao Paulo Medical School. Av. Dr. Eneas de Carvalho Aguiar, 44 1º SS, bloco 2 05403-000 São Paulo, Brazil. Phone: 55-11-3069 5563 or 5541. Fax: 55-11- 3069 5279. E-mail: anpnadia@incor.usp.br

# El lumen estrecho de la arteria coronaria derecha en pacientes chagásicos crónicos está asociado con lesiones de adelgazamientos segmentales de los ventrículos. Invest Clin 2010: 51(4): 531 - 539

Palabras clave: Enfermedad de chagas, lesiones isquémicas, fenómeno "steal", arritmia, fibrosis.

Resumen. Adelgazamientos segmentares del miocardio son frecuentes lesiones en la cardiomiopatía crónica chagásica (CCC), principalmente en el ápice de la región posterior del ventrículo izquierdo, cuya etiopatogenia todavía no está bien conocida. En trabajos anteriores se observó intensa dilatación de la micro circulación que podría llevar a isquemia en regiones de irrigaciones limítrofes. Este estudio analizó si estrechez de las arterias epicárdicas in CCC podrían explicar las lesiones de adelgazamientos ventriculares. Se compararon 2 grupos de corazones con pesos semejantes: 11 corazones de pacientes con CCC versus 4 corazones de pacientes con cardiomiopatia dilatada idiopática (IDCM). Como controles normales fueran estudiados 3 corazones no dilatados y con pesos normales. No estuvieron presentes placas ateroscleróticas en los principales ramos de las arterias coronarias epicárdicas. Las áreas de lumen en cortes transversales de los segmentos proximales e distales arteriales fueran medidas por histología. Los corazones con CCC mostraron una media de lumen menor en el ramo de la coronaria derecha que en los con IDCM, tanto en los segmentos proximales  $(4,3 \pm 1,4 vs 6,6 \pm 2,0 mm^2; p=$ 0,02) como en los distales  $(1, 6 \pm 1, 0 \text{ vs } 3, 4 \pm 0, 9 \text{ mm}^2; p = 0,01)$  y ninguna diferencia estadística fue observada cuando se compararon con los corazones normales  $(2,7 \pm 1,3 \text{ vs } 1,5 \pm 0,3 \text{ mm}^2)$  tanto proximal (p= 0,2) como distal (p=0,11). Adelgazamientos ventriculares en pacientes con CCC parecen ser lesiones isquémicas en territorios distales, irrigados por la arteria coronaria derecha, posiblemente por un fenómeno de sustracción por la coronaria izquierda, debido a vasodilatación de micro circulación.

Received: 23-04-2010. Accepted: 07-07-2010.

## **INTRODUCTION**

Chronic chagasic cardiopathy (CCC) occurs after a long period without symptoms (called "indeterminate form"), following an infection by the hemoflagellate protozoan Trypanosoma cruzi, transmitted by the Triatominae subfamily of insects. Thirty percent of the infected individuals present heart failure in the chronic phase, which is associated with myocarditis and diffuse fibrosis. Segments of ventricular myocardium in CCC are frequently thin, the myocardium substituted by fibrosis. One of these segments is the so called "apical lesion" which is pathognomonic of Chagas disease (1, 2). The posterior-latero basal region of the left ventricle is also frequently thinned; myocardial wall mostly substituted by fibrosis, and it is associated with development of supraventricular tachycardia (SVT). Complete or partial atrioventricular (AV) blocks, left anterior bundle branch block and right bundle branch block are associated with replacement of the conducting tissue by fibrosis and/or adipose tissue (3). Intramural reentry is a suggested mechanism of SVT after myocardial infarction (4). Acquatella and co-works have demonstrated the importance of using M-mode and two-dimensional echocardiography to detect the septal posterior wall pattern and the apex aneurysm in CCC patients (5).

The pathogenesis of CCC remains controversial. According to some authors, autoimmunity has an important role (6), but antigens from the parasite were associated with myocardial inflammation (7, 8), and intense immunological response would injury noninfected myocardial fibers (9).

Idiopathic dilated cardiomyopathy (IDCM) has many similarities with chronic Chagas' cardiopathy, however with less interstitial fibrosis (10) and without segmental areas of myocardial wall thinning as described in CCC.

Ischemia due to vascular obstruction and abnormalities in the myocardial microcirculation have been proposed in CCC (11-13). Focal microvascular spasm associated with direct or indirect injury to endothelial cells by the parasite also has been imputed (14). However, none of these findings explain the extensive segmental fibrosis present in particular regions of chagasic hearts.

In a previous study, we observed severe dilatation of microcirculation in CCC compared with normal or IDCM hearts, which was interpreted as a factor for the development of ischemic injuries in the "watershed' regions (15). Here we investigated if luminal areas of epicardial coronary arteries would be diminished in CCC that might be contributing for the development of ischemic lesions.

# MATERIAL AND METHODS

The Scientific and Ethic Committee of Heart Institute (InCor) of Sao Paulo University Medical School on human research approved this study and an informed consent approving the use of necropsy material for research was signed for the patient's families before admission of the autopsy.

We analyzed hearts obtained at autopsy from the following three groups: Group 1 (CCC): eleven patients who presented with heart failure and arrhythmia (nine males and two females; mean age: 44 ± 16 years; median age: 43 years); Group 2 (IDCM) – four patients who presented with heart failure without arrhytmias (three males and one female; mean age:  $54 \pm 13$ vears; median age: 49 years; and Group 3 (controls): three patients who died of sudden or accidental death without associated cardiomyopathy (two males and one female); mean age: 37 +10 years; median age: 38 years. Following cannulation, the coronary arteries in the hearts were perfused with 2% paraformaldehyde at a constant (80 mmHg) pressure for 30 min; fixation of the hearts was completed by immersing them in 10% saline-buffered formalin for 24 h. The first and last centimeters of the right coronary (RCA), left anterior descending (LAD), posterior descending (PD), and circumflex (CX) coronary arteries were then cross-sectioned for histological examination. The coronary artery samples were routinely processed for paraffin-embedded histological examination, and 4-µm thickness sections were stained with hematoxylin and eosin (H&E). Transmural myocardial samples from the right lateral ventricular wall, basal posterior wall, left lateral ventricular wall, and left ventricular apex also were stained using the H&E, Masson's trichrome methods. The image analysis system (Leica, Benfheim, Germany) was used to measure the cross-sectional luminal areas of the main epicardial coronary arteries and thickness of myocardium wall of right ventricles.

Statistical analysis was done comparing the vessel diameters from three groups G1, G2 and G2 by one way of variance (ANOVA) followed by Tukey test (pairwise multiple comparison procedure) or one way analysis of variance on ranks (Kruskal-Wallis) followed by Dunn's method when normality test failed (p<0.05 was considered statistically significant).

#### RESULTS

The mean weights of the hearts were respectively G1 (CCC)  $559g \pm 129$ , (median 530g); G2 (IDCM)  $531g \pm 28$ . (median 533g) and G3 (control) 386  $g \pm 90$ (median 350g), without difference between CCC and IDCM hearts, both higher than controls (p= 0.05).

Macroscopic evaluation revealed the characteristic increase of heart size and thinning of the lateral-posterior basal wall, as well as a left apical aneurysm in all CCC hearts (Fig. 1). Histological examination detected extensive replacement of the myocardium by fibrous tissue in the basal posterior left ventricular wall, with islands of viable myocardial fibers among the fibrosis accompanied by mononuclear inflammatory infiltration. The fibrosis extended irregularly from the endocardium to the subepicardial region and reaches the His bundle (Fig. 2). The borders between viable myocardial region and the fibrotic area were irregular. Surviving myocardial fibers exhibited cytoplasmatic edema and myocytolysis (Fig. 3). Three hearts in the CCC group also exhibited wide replacement of the right ventricular wall by adipose tissue. The IDCM group did not show ventricular segmental fibrosis as the hearts of patients with CCC, but presented small and wide-

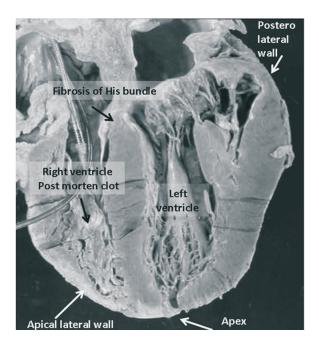

Fig. 1. External macroscopic view of typical CCC with heart failure showing dilated cardiac chambers. The heart shows thinning of posterior lateral wall of left ventricle (LV) and apical lateral wall of right ventricle (RV). We could also see aneurysmatic lesion of apex and fibrosis of His bundle (white arrows).

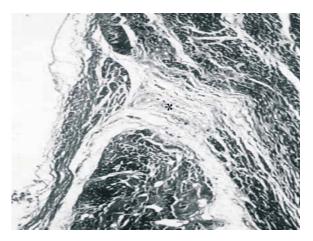

Fig. 2. Microscopic view of fibrosis of His bundle. Objective magnification x 2.5.

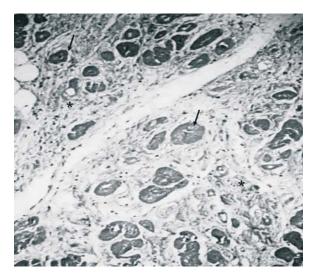

Fig. 3. Microscopic views showing myocardium mostly substituted by fibrosis (asterisk). The arrows indicate islands of survival myocardial fibers in middle of fibrosis Objective magnification x 2.5.

spread foci, atrophy and myocytolysis of myocardial fibers.

The mean cross-sectional luminal areas of epicardial coronary artery branch from G1, G2 and G3 in proximal and distal segments are shown in Table I. G1 and G2 groups of dilated hearts had similar increased weights and were expected to have enlarged epicardial coronary arterial lumen. However, it occurred only in G2, in the right coronary artery (RCA): p=0.01, by analysis of variance.

Right coronary artery (RCA) of chagasic hearts (G1) exhibited significantly lower mean luminal areas than IDCM (G2), both in proximal ( $4.3 \pm 1.4 vs 6.6 \pm 2.0$ mm<sup>2</sup>) p=0.05 and distal segments ( $1.6 \pm$  $1.0 vs 3.4 \pm 0.9$  mm<sup>2</sup>), p= 0.01(Tukey test). G1 luminal areas did not differ with the control (G3), in both proximal ( $2.7 \pm$ 1.3 mm<sup>2</sup>), p=0.2 and distal ( $1.5 \pm 0.3$ mm<sup>2</sup>) segments (p=0.11, Tukey test).

LAD in proximal segment presented higher means  $(7.4 \pm 4.2)$  in IDCM than CCC (4.5  $\pm$  1.8) and controls (5.0  $\pm$  0.7), but were not statistically significant (p=0.15, Kruskal-Wallis test). In distal segments the values did not differ: G1 (1.0  $\pm$ 0.6; G2 (1.1  $\pm$  0.7) and G3 (1.4  $\pm$  1.0), p=0.7. The posterior descending artery (PD) in CCC hearts had the smallest mean luminal area  $(0.48 \pm 0.31)$ , but without difference between statistic groups (p=0.51). The sums of the mean cross-sectional luminal areas of the all proximal coronary segments were in G1, G2 and G3, re-

Artery	Segment	G1 (CCC) n=11	G2 (IDCM) n=04	G3 (control) n=03	р		
RCA	Proximal	4.3 (1.4)	6.6 (2.0)	2.7 (1.3)	0.10*		
	Distal	1.6 (1.0)	3.4 (0.9)	1.5 (0.3)	0.01*		
LAD	Proximal	4.5 (1.8)	7.4 (4.2)	5.0 (0.7)	0.15**		
	Distal	1.0 (0.6)	1.1 (0.7)	1.4 (1.0)	0.68*		
СХ	Proximal	2.8 (1.5)	4.9 (2.6)	4.8 (3.3)	0.16*		
	Distal	1.6 (1.4)	2.1 (2.1)	1.9 (0.8)	0.80**		
PD	Distal	0.5 (0.3)	1.2 (1.1)	0.8 (0.7)	0.51**		

 TABLE I

 MEAN (SD) VALUES OF LUMINAL AREAS (mm²) OF DISTAL AND PROXIMAL SEGMENTS OF

 EPICARDIAL CORONARY ARTERY BRANCHES

CCC: Chronic Chagasic Cardiopathy. IDCM: Idiopathic Dilated Cardiomyopathy. Control: Normal hearts. RCA: right coronary artery. LAD: left anterior descending. CX: circumflex artery. PD: posterior descending artery. \* One Way Analysis of Variance. \*\* Kruskal-Wallis tests. p values <0.05 considered significant (One Way Analysis of Variance).

0.81 \*

spectively:  $11.6 \pm 3.7$ ;  $18.9 \pm 8.0$  and 12.4 $\pm$  3.0. No atheromatose plaques were seen in CCC.

The measures of length of coronary artery branches are showed at Table II and we observe no difference (all p > 0.05) in the length of these branches among groups.

#### DISCUSSION

Segments with thin myocardial wall, where the myocardium is substituted by fibrosis, are seen in the apex and poste-

7.2 (2.2)

PD

rior-basal regions of the left ventricle in CCC. In previous works in CCC necropsies we observed that the myocardium presented severe microvessel dilatation, in association with severe myocarditis; we proposed that such arteriolar dilatation could lead to a low blood pressure perfusion and ischemic lesions in watershed regions (11, 15) (Fig. 4). The ventricular tachycardia is the most important arrhythmia and may cause death in CCC, and it has been associated with the presence of fibrosis at the posterior basal region of left ventricle (16,

6.3(1.5)

LENGTH (cm) OF CORONARY ARTERY BRANCHES (SD)							
Coronary branch	G1	G2	G3	p values			
RCA	11.8 (2.3)	12.2 (2.4)	10.7 (1.5)	0.65 *			
LAD	12.2 (2.1)	12.0 (1.8)	11.3 (0.6)	0.79 *			
CX	4.7 (1.4)	4.5 (1.7)	6.0 (2.6)	0.47 *			

TABLE II

RCA: right coronary artery. LAD: left anterior descending. CX: circumflex artery. PD: posterior descending artery. \* One Way Analysis of Variance. p values <0.05 considered significant.

6.7(2.1)

RG CX Distal Proximal **Crux cordis** AD CCC His bundle irrigation Se Dilated Microcirculation RV PD Ischemia in watershed regions IDCM LV - Left ventricle RV - Right ventricle Microcirculation AV - Aortic valve RC-- Right coronary artery CX - Circunflex artery PD - Posterior descending AD - Anterior descending

Fig. 4. Schematic representation of blood flow in coronary arteries and microcirculation. Schematic purpose of ischemia in watershed region that may explain wide ischemic lesions in chagasic hearts.

17). Sustained ventricular tachveardia (SVT) in ischemic hearts is mainly due to the electrical reentry phenomenon in myocardial infarction or scar regions (18). Interconnected islands of surviving myocardial fibers in the middle of fibrotic tissue results in slowed myocardial conduction and development of SVT (19-21). Reentrant circuits also seem to be responsible for ventricular tachycardia in chagasic patients (22). Severe SVT in CCC was successfully treated with radio-frequency ablation of an aneurysmatic lesion located in the basal inferior wall (17).

Favoring our hypothesis that substitution by fibrosis in posterior lateral regions is a frequent complication in CCC (23), delayed contrast magnetic resonance image (24) showed the same lesion in vivo. In this study we confirmed these findings as all CCC hearts present fibrotic thinning of the lateral-posterior basal wall and apex of left ventricle, with an aspect of healed ischemic lesion.

As it is expected for hypertrophic dilated hearts (with increased weight), the IDCM group had increased lumen diameters of epicardial coronary arteries, mainly the RCA and LAD as compared with normal hearts. However, in CCC, the mean luminal areas did not present any difference with the normal weight hearts and, compared with IDCM, the RCA had significant lower diameters. Then, we concluded that a diffuse narrowing of the right coronary artery is present in CCC and it may contribute to distal ischemia, mainly in the watershed regions of the descending posterior and descending anterior coronary branches. It would induce myocardium fibrotic thinning of the apex of left ventricle. The watershed region between distal right coronary and circumflex branches may cause ischemia at the basal inferior of left ventricular wall. In addition, the first septal artery (originating from the descending artery) irrigates the conduction system in a double irrigation with AV node artery (originating from RCA at the crux cordis). The lack of irrigation by the RCA may lead to fibrosis at the right part of the conduction system. Also, narrowing of the RCA may cause fibrosis and adipose tissue replacement of the right ventricle resembling arrhythmogenic right ventricle dysplasia; an aspect described in CCC (25).

Trying to understand why there is a particular decreased luminal area in one arterial epicardial branch, we formulate a hypothesis of steal phenomenon (see schematic representation at right in Fig. 4). As we have already reported, these hearts usually present dilatation of microcirculation (10), with lack of pressure control for a good blood flow distribution and a steal phenomenon may occur during the diastole. When the aortic valve leaflets close, the blood flow would be sucked by the left branch orifice as this branch has a descending trajectory. Differently, the right branch orifice has a perpendicular trajectory to the heart position.

Torres and co-works have demonstrated that CCC patients have an abnormality of the coronary endothelium–dependent vasodilatation and this could play a role in the symptoms of myocardial ischemia (chest pain) and segmental wall motion abnormalities (26). The cause of this abnormal vessel wall response may be related to the parasite. It has been proposed that infective forms of the *T crusi* can chemically modify the surfaces of myocardial and vascular endothelial cells by parasite neuraminidase cause desialyzation (27).

In conclusion, the present work shows that CCC patients present decreased luminal area in RCA. We suggest that thin segments of the myocardial wall with substitution by fibrosis, frequently present in these patients, may be related to chronic ischemia due to a decreased luminal area of the right coronary artery and steal phenomenon induced by microvessel dilatation.

Our findings may explain similarities referring to arrhythmias observed between post-MI and CCC patients. Further studies with higher number of cases and in vivo studies are needed to validate our hypothesis.

## ACKNOWLEDGMENTS

This project has been funded by Fundação de Amparo à Pesquisa do Estado de São Paulo (FAPESP) grants 1999/ 00322-9, and Fundação Zerbini (FZ), Brazil.

### REFERENCES

- 1. **Rossi MA, Bestetti RB.** Hipótese Unificada sobre a patogênese da cardiopatia chgásica crônica. Implicações terapêuticas. Arq Bras Cardiol 1995; 64:255-260.
- 2. Rosenbaum MB, Alvarez AJ. The electrocardiogram in chronic chagasic myocarditis. Am Heart J 1955; 50:492-527.
- 3. Andrade ZA, Andrade SG, Oliveira GB. Histopathology of the conducting tissue of the heart in Chagas' myocarditis. Am Heart J 1978; 93:316-324.
- 4. **Kramer JB, Saffitz JE, Witkowski FX.** Intramural reentry as a mechanism of ventricular tachycardia during evolving canine myocardial infarction. Circ Res 1985; 56:736-754.
- Acquatella H, Schiller NB, Puigbó JJ, Giordano H, Suárez JA, Casal H, Arreaza N, Valecillos R, Hirschaut E. M-mode and two-dimensional echocardiography in chronic Chagas' heart disease. Circulation 1980; 62:787-799.
- Cunha Neto, E, Duranti M, Gruber A Z. Autoimmunity in Chagas' disease cardiopathy: biological relevance of cardiac myosin-specific epitope cross-reactive to an immunodominant *Trypanosoma crusi* antigen. Proc Nat Ac Sc 1995; 92:3541-3545.
- 7. Higuchi Ml, Brito T, Reis MM, Barbosa A, Bellotti G, Barreto ACP, Pileggi F. Corre-

lation between *Trypanosoma cruzi* parasitism and myocardial inflammatory infiltrate in human chronic chagasic myocarditis: Light microscopy and immunohistochemical findings. Cardiovasc Pathol 1993; 2: 101-106.

- 8. Palomino SAP, Aiello VD, Higuchi ML. Systematic mapping of hearts from chronic chagasic patients: the association between the occurrence of histopathological lesions and *Trypanosoma crusi* antigens. Ann Trop Med Parasitol 2000; 94:571-579.
- 9. Reis MM, Higuchi ML, Benvenuti LA. An in situ quantitative immunohistochemical study of cytokines and IL-2R in chronic human chagasic myocarditis: correlation with the presence of myocardial Trypanosoma cruzi antigens. Clin Immunopathol 1997; 83:165-172.
- 10. Higuchi ML, Fukasawa S, Brito T. Different microcirculatory and interstitial matrix patterns in idiopathic dilated cardiomyopathy and Chagas' disease: a three dimensional confocal microscopy study. Heart 1999; 82:270-285.
- 11. **Rossi MA.** Microvascular changes as a cause of chronic cardiomyopathy in Chagas' disease. Am Heart J 1990; 120:233-236.
- 12. Rossi MA, Bestetti RB. The challenge of chagasic cardiomyopathy: the pathological roles of autonomic abnormalities, autoimmune mechanisms and Microvascular changes, and therapeutic implications. Cardiol 1995; 86:1-7.
- 13. Ramos SG, Rossi MA. Microcirculation and Chagas' disease hypothesis and recent results. Rev Inst Med Trop S Paulo 1999; 41:123-129.
- 14. Factor SM, Cho S, Wittner M. Abnormalities of the coronary circulation in acute murine Chagas' disease. Ann Trop Med Hyg 1985; 34:246-253.
- 15. **Higuchi ML.** Human chronic chagasic cardiopathy: participation of parasite antigens, subsets of lymphocytes, cytokines and microvascular abnormalities. Mem Inst Oswaldo Cruz 1999; 94:223-227.
- 16. Rochitte CE, Oliveira PF, Andrade JM. Myocardial delayed enhancement by mag-

netic resonance imaging in patients with Chagas' disease. J Am Coll Cardiol 2005; 46:1553-1558.

- 17. Scanavacca M, Sosa E, D'Avila AL. Higuchi ML. Radiofrequency ablation of sustained ventricular tachycardia related to the mitral isthmus in Chagas' disease. PACE 2002, 25:368-371.
- Stevenson WG. Mechanisms and management of arrhythmias in heart failure. Cur Opin Cardiol 1995; 10:274-281.
- 19. de Bakker JM, Coronel R, Tasseron S, Wilde AM, Opthof T, Jansen MJ, van Capelle FJL, Becker A E, Jambroes G. Ventricular tachycardia in the infarcted, Langendorff-perfused human hearts role of the arrangement of surviving cardiac fibers. J Am Col of Cardiol 1990; 15:1594-1607.
- 20. Bakker JMT, van Capelle FJL, Janse MJ. Reentry as a cause of ventricular tachycardia in patients with chronic ischemic heart disease: electrophysiologic and anatomic correlation. Circul1988; 77:589-606.
- 21. Yutani C, Imakita M, Ishibashi UH. Histopathological analysis of surgically resected myocardium in patients with sustained ventricular tachycardia. Acta Pathol 1988; 38:605-613.

- 22. Tavora MZ, Mehta N, Silva RM. Characteristics and identification of sites of chagasic ventricular tachycardia by endocardial mapping. Arq Bras Cardiol 1999; 72: 451-474.
- 23. Higuchi ML, Benvenuti LA, Reis MM, Metzger M. Pathophysiology of the heart in Chagas' disease: current status and new developments. Cardiovase Res 2003; 60: 96:107.
- 24. Rochitte CE, Nacif MS, de Oliveira Junior AC, Siqueira-Batista R, Marchiori E. Cardiac magnetic resonance in Chagas' disease. Artif Organs 2007; 31:259-267.
- 25. **Rossi MA.** Chronic Chagas cardiopathy as a model for an insight on the pathogenesis of arrhythmogenic right ventricular cardiomyopathy. Arq Bras Cardiol 1995; 65:3-5.
- 26. Torres FW, Acquatella H, Condado JA, Dinsmore R, Palacios IF. Coronary vascular reactivity is abnormal in patients with Chagas'disease. Am Heart J 1995; 129: 995-1001.
- 27. Libby P, Alroy J, Pereira ME. A neuraminidase from Trypanosoma cruzi removes sialic acid from the surface of mammalian myocardial and endothelial cells. J Clin Invest 1986; 77:127-135.